

Assessment of Taeniasis-Cysticercosis Status Using Multiple Laboratory Diagnostic Tools in Banti Village, Mimika, Papua

Helena Ulyyartha Pangaribuan^{1*}, I Kadek Swastika², Akira Ito³, Darma Irawan⁴

¹National Institute Health Research & Development, Ministry of Health Republic Indonesia

²Department of Parasitology Udayana University, Denpasar, Bali, Indonesia

³Department of Parasitology Asahikawa Medical University, Hokkaido, Japan

⁴PT Freeport Indonesia Hospital, Tembagapura, Papua, Indonesia

*Corresponding Author. Email: helenartha@yahoo.co.uk

ABSTRACT

PT Freeport Indonesia Hospital located in Tembagapura, District Mimika, Papua, reported three neurocysticercosis (NCC) suspected cases with acute symptomatic seizures, epilepsy and headaches in 2014. Computed tomography (CT) revealed multiple cystic lesions in the brain and disseminated cysticercosis in the leg. With national control program initiative, the assessment was conducted in 2015. This study aimed to understand the prevalence of *T. solium* taeniasis and cysticercosis among the community in Banti Village. Methods: A cross-sectional study was conducted in Banti Village. Each individual was questioned about taeniasis and their eating habit, and also provided fecal and blood samples. All fecal samples were examined for presence of *Taenia* spp eggs and soil-transmitted helminth (STH) eggs by Kato Katz technique, and serum samples were tested for specific IgG antibodies to *T. solium* cysticercus by an enzyme-linked immunosorbent assay (ELISA). Results: CT revealed three NCC cases with partially calcified, multiple cysts in the brain and one case was disseminated cysticercosis. Two of them were analyzed serologically. One was positive and the other was just under the cut-off value. A total of 132 local people was involved in the study. There was no *Taenia* egg positive. Moreover, 60.6% of them (80/132) were positive for eggs of STHs (*Ascaris*, *Trichuris* or hookworm). Fifteen of 131 people who were sero-negative showed relatively higher OD values close to the cut-off values. They should be followed up if they become positive or not. Eating raw pork warmed under hot stones, known as 'Bakar Batu', is traditional in Papua. Patients claimed that they continued this practice as an important part of their culture. This case report result is illustrative of the risk of veiled NCC associated with the habit of eating raw pork. These patients are regarded as indigenous as NCC cases of infected in Mimika District, Papua. Further studies towards control of NCC are an urgent task.

Keywords: assessment, taeniasis, cysticercosis, NCC

1. INTRODUCTION

Intestinal Taeniasis is caused by both *T. solium* and *T. saginata*. The part of taeniasis life cycle is human as definite host, pig as intermediate host and *Cysticercus cellulosae* (larva) as Infective stage. The infection is derived from consuming inadequately cooked pork containing cysticercus cellulosae (measly pork) and usually in persons of low socio-economic condition with poor sanitation. But cysticercosis may occur in any person residing in endemic areas, even in vegetarians because the mode of infection is contamination of food or drink with egg deposited in soil [3,4,11,13,15].

Human cysticercosis is caused by larval stage (cysticercus cellulosae) of *T. solium*. *Cysticercus cellulosae* may be solitary or more often multiple. Any organ or tissue may be involved, the most common being subcutaneous tissues and

muscles. It may also affect the eyes, brain, and less often the heart, liver, lungs, abdominal cavity, and spinal cord. The cysticercus is surrounded by a fibrous capsule except in the eye and ventricles of the brain. The larvae evoke a cellular reaction starting with infiltration of neutrophils, eosinophils, lymphocytes, plasma cells, and at times, giant cells. This is followed by fibrosis and death of the larva with eventual calcification. The clinical features depend on the site affected. Subcutaneous nodules are mostly asymptomatic, Muscular cysticercosis may cause acute myositis, Neurocysticercosis (cysticercosis of brain) is the most common and most serious form of cysticercosis. About 70% of adult-onset epilepsy is due to neurocysticercosis [4].

T. solium is disseminated around the world where swine are raised for human utilization. The recurrence has diminished in created nations owing to stricter meat review, superior cleanliness and superior clean offices. The dispersion of

cysticercosis coincides with the dispersion of *T. solium*. In Ethiopia, Kenya and of the 10% population of the Democratic Republic of Congo infected, in Madagascar indeed 16% [10].

In Indonesia, Papua has recorded endemic for taeniasis/cysticercosis.[19] In 2014, Three suspected NCC patients were reported by PT Freeport Indonesia Hospital located in Tembagapura, District Mimika, Papua, with clinical sign; acute symptomatic seizures, epilepsy and

2. METHOD

One study village nearby the Tembaga Pura Hospital was selected to understand the prevalence of *T. solium* taeniasis and cysticercosis among the community in Banti Village. Banti itself is located at an altitude of approximately 1500 m above sea level. With this height the average reaches 15-18°C and is almost always foggy. The people of Papua who live in Banti are the mostly Amungme tribe, one of the largest tribes in Papua. Besides Amungme. The village is located 35,36 kilometers from Timika City, the capital city of Mimika District. Total Population of Banti village is approximately 3,000 people, most identifying with Christian faith where several pigs are raised, most of them left roaming.[9]

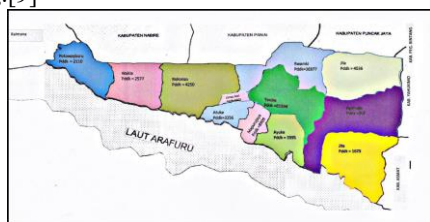

Figure 1. Map of Timika District [12]

The data were collected as part of a cross-sectional study on the microscopic and seroprevalence of Taniasis/cysticercosis and STH conducted September 2015. The sample size calculation was performed using a single proportion formula: $N = P(1-p) Z^2/d^2$, where P = prevalence of estimated neurocysticercosis from WHO (30%), Z = level of confidence, 1.96 and d = 5% marginal error, which gave a minimum sample size of 108 peoples.

Stool samples were collected in Banti Village at least 108 samples aged 10 years and above this age group was particularly targeted because they are the most likely members of the community who could attend and actively participate in occasions where eating raw pork warmed under hot stones, known as 'Bakar Batu', is traditional in Papua. We distributed the stool container while implement health education to the community. The next day, stool and blood samples were collected for examination. Each of the subject was provided with a unique identification (ID) code to identify each individual and avoiding repetitive sampling. After collection of the whole blood, allow the blood to clot by leaving it undisturbed at room temperature. This usually takes 30 minutes and no more than an hour. Remove the clot by centrifuging at 1,000-2,000 x g for 10 minutes. The resulting supernatant is designated serum

headaches. The Computed tomography (CT) revealed multiple cystic lesions in the brain and disseminated cysticercosis in the leg. Furthermore, the national program dispatches the team to investigate as a part of public health surveillance. The hospital located nearby Banti Village. Therefore, the assessment was conducted in Banti Village with objective to understand the prevalence of *T. solium* taeniasis and cysticercosis among the community in Banti Village.

The Kato-Katz technique (cellophane faecal thick smear) was employed for the determination of the level of intestinal *Taenia solium* ova/eggs and STH in collected stool samples. The infestation was determined by microscopically examining 41.7mg of faecal material and systematically counting the eggs in the faecal specimens. To increase the visibility of the parasite eggs, the cellophane was soaked in a 3% methylene blue for 24 hours before usage. For serum samples this methods using glycoprotein as ELISA antigens were prepared by cation-exchange chromatography from *T. solium* cyst fluid. The result was evaluated by ELISA plate reader using the optical density at 405 nm (OD405). The cut off value was set as the mean OD value plus 4 SD of serum samples from 20 healthy human serum. To confirm that the ELISA was carried out appropriately, one positive control pooled serum sample from a confirmed human cysticercosis *T. solium*. This activity was part of the investigation and supervision of public health surveillance of the national program so the approval from Research Ethics Committee is not required but all assay follow procedures standard procedures and be subject to rigorous ethical assessment.

3. RESULTS AND DISCUSSION

Characteristics of the study population

The result showed that 68% of samples were females and males 32% and the mean age of children. The occupation of the majority of the samples was student. 87% respondents claimed to have participated in a culture of eating raw pork warmed under a hot stone.

Prevalence of Taeniasis and soil-transmitted helminthiasis

A total 132 inhabitants in Banti village were participated in this study. There was no *Taenia* egg positive through Kato katz examination. Moreover, 60.6% of them (80/132) were positive for eggs of STHs (*Ascaris*, *Trichuris* or hookworm) see Table 1.

Table 1. Presenting the Prevalence of Taeniasis and STH by age group

Age (years)	No. examined		No. of infected		No. of infected	
	M	F	%infected Taeniasis	%infected STH		
10-15	29	38	0	0	41	31.06
16-30	7	27	0	0	23	17.42
31-45	4	21	0	0	13	9.85
46+	2	4	0	0	3	2.27
Total	42	90	0	0	80	60.61

For STH infection, the most frequently identified species of *A. lumbricoides* (34.85%), *Trichiuris trihiura* (31.82%) and hookworm (5.2%) (Table 2). We found 80 inhabitants with at least one infection of STH (60,61%)

Table 2. STH infection by species

Table 2. STH Infection by Species				
Total Samples	Result			no. of Any infection
	STH Species			
	Al	Tt	Hw	
	No. Positive	No. Positive	No. Positive	
132	46	42	7	80
(%)	34.85	31.82	5.3	60.61

The Three suspected NCC patients were examined by Computed tomography (CT). Patient's condition presentation can be seen based in brain CT and leg below.

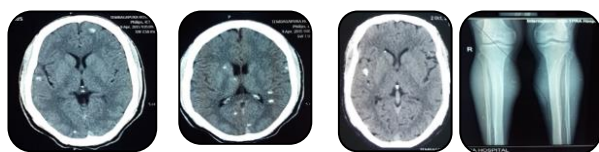

Figure 2. A 27 yrs old-patient

Figure 3 A 28 years old-

Figure 4. A45 years old-patient

A45 years

The CT showing multiple calcifications in patients with nodular calcified stage of NCC. CT is better than MRI in depicting the calcified nodule.[8,13] Patient (3) showed disseminated cysticercosis in the leg.

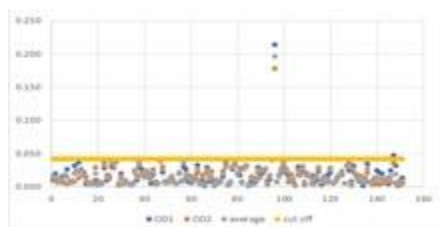

Figure 5. Elisa Rseults

A total 131 serum samples were examined at Departement Parasitology, Faculty of Medicine Udayana University, Denpasar Bali. Based on the result was evaluated by ELISA plate reader using the optical density at 405 nm (OD405). Serology revealed that one of the 131 serum samples was positive (0.196, cut off 0.042)

Fifteen of 131 people who were sero-negative showed relatively higher OD values close to the cut-off values. Two from 3 suspected NCC patients included in serum samples for ELISA examination. The three patients result with multiple diagnosis to confirm the diagnosis can be analyze in Table 4.

Table 4. Multiple Diagnosis for NCC

No	Age	Gender	CT	Serology	Diagnosis
1	27	male	Brain CT	+ (0.196)	Active NCC
2	28	male	Brain CT	+/- (0.041)	Active NCC
3	45	male	Brain CT	Not done	Active NCC & DCC

This study showed that soil-transmitted helminth infections are prevalent among inhabitants in Banti village but no taenia ova presence in among inhabitant, Jayaprakash et.al noted that sedimentation, flotation and kato katz test are concentration method but they have low sensitivity for Taenia egg and cannot differentiate between *T. Solium* and *T. saginata*. For serology test for *T. solium* tapeworm stage specific antibody have been advanced as research technique [6].

The serology result presented one suspect of NCC was positive and the other case close to cut off value. Limitation of this study, we cannot examined the third NCC suspect due to patient consent. Several more cases showing OD value >0.020 or >0.030 may become positive if any further follow up from local public health as a part of surveillance. Human taeniasis is generally asymptomatic, although abdominal discomfort and weight loss have been reported [1]. For further study the specific coproantigen detection by ELISA and PCR will improve the screening for *T. solium* carriers among healthy individuals from endemic areas.[2] *T. solium* taeniasis carriers can possibly contaminate others or as public health treat (or themselves through autoinfection) is particularly troubling when considering that populaces from known *T. solium* endemic.[19] However, in endemic areas, where environmental exposure to NCC is high, a significant proportion of individuals from the general population will test positive for antibodies despite not having active NCC infection. This can lead to overestimation of NCC prevalence within study populations [20].

The diagnosis of neurocysticercosis is difficult because clinical manifestations are nonspecific, most neuroimaging findings are not pathognomonic. A set of diagnostic criteria was proposed recently revisited based on objective clinical, imaging, immunological, and epidemiological data. [2,7]. The present finding shows, the clinical suspicion in patients of endemic areas associated with diagnostic of imagine (CT) and Enzyme Linked ImmunoSorbent Assay (ELISA) contributes to reaching the NCC diagnosis[13].

The three patients participated eating raw pork warmed under hot stones. For patients with only calcified lesions, there was also consensus that there was no role for antiparasitic agents because the cysts are already dead. The recent depiction of contrast enhancement and edema around calcified brain sores driven to talk of whether there will be a part for anti-inflammatory medicine in such patients, but no controlled information exist however [2,7]. Multiple calcifications in patients with nodular calcified stage of NCC of three suspect of NCC with history of epileptic seizures and patient who like living in the area where cysticercosis is still endemic so Sudewi et.al concluded the diagnosis of NCC [5,14,16]. Disseminated cysticercosis (DCC) is an unprecedented frame generally detailed in endemic countries. There's broad dissemination of the cysticerci in for all intents and purposes any portion of the body. Signs and symptoms depend upon the area and number of the cysticerci and host's immune respond. Commonly, patients display with extension of the muscles, subcutaneous and lingual nodules [17].

4. CONCLUSION

Three NCC patients with partially calcified, multiple cysts in the brain and one case was disseminated cysticercosis and supported by combination of clinical findings, the cysticercus-specific IgG antibody level as determined with ELISA and noninvasive imaging findings CT. Patients associated with the habit of eating raw pork. These patients are regarded as indigenous as NCC cases of infected in Mimika District, Papua. Additional studies are needed to better elaborate the epidemiology of *T. solium* in Mimika district or Papua and toward control of NCC.

ACKNOWLEDGMENT

The authors would like to thank communities in Banti Village for their participation and PT Freeport Indonesia Hospital, PHO of Papua, DHO of Mimika District and Department of Parasitology, Faculty of Medicine, University of Udayana, Denpasar- Bali for their cooperation.

REFERENCES

- [1] Anna L Okello, Lian Francesca Thomas. 2017. "Human taeniasis: current insights into prevention management strategies in endemic countries." *Dove Press, Risk Management and Healthcare Policy*.
- [2] Brutto, Oscar H Del. 2012. "Neurocysticercosis: A Review." *The Scientific World Journal* doi:10.1100/2012/159821.
- [3] Christopher, Rowe et.al. 2014. "Knobbly knees and epilepsy: an interesting case linking the two?" *BMJ Case Rep* doi:10.1136/bcr-2014-207781.
- [4] Ck Jayaram Paniker, Sougata Ghosh. 2013. *Paniker's Textbook of Medical Parasitology, Seventh Edition*. India: Jaypee Brothers Medical Publishers (P) Ltd.
- [5] DeGiorgio, Christopher M et.al. May 2004. "Neurocysticercosis." *American Epilepsy Society* doi : 10.1111/j.1535-7597.20014.43008.x.
- [6] et.al, Venkatesan Jayaprakash. 15 August 2019. *Medicinal Chemistry of Neglected and Tropical Diseases: Advances in the Design and Synthesis of Antimicrobial Agents*. India: CRC Press, Science Publisher Book.
- [7] Gracia, Hector H et.al. Oct. 2002. "Current Concensus Guidelines for Treatment of Neurocysticercosis." *Clinical Microbiology Reviews*, p. 747–756 Vol. 15, No. 4 747–756 Vol. 15, No. 4.
- [8] Hayama, Eric T Kimura. 2010. "Neurocysticercosis: Radiologic-Pathologic Correlation." *RadioGraphics* 30:1705–1719 • Published online 10.1148/rg.306105522.
- [9] Kompas. 2017. *RS Waa Banti, Fasilitas Kesehatan Lengkap di Kaki Pegunungan Papua*. March 27. <https://lifestyle.kompas.com/read/2017/03/27/120315123/rs.waa.banti.fasilitas.kesehatan.lengkap.di.kaki.pegunungan.papua?page=all>.
- [10] Organization, World Health. 2019. *Taeniasis/Cysticercosis*. Accessed August 29, 2019. <https://www.who.int/zoonoses/diseases/taeniasis/en/>.
- [11] Rajshekhar, Vedantam. 2016. "Neurocysticercosis: Diagnostic problems & current therapeutic strategies." *Indian J Med Res* p 319-326.
- [12] RI, Kementerian Kesehatan. 2012. "Profil Kesehatan Kabupaten Mimika Tahun 2012." www.depkes.go.id. http://www.depkes.go.id/resources/download/profil/PROFIL_KAB_KOTA_2012/9412_Papua_Kab_Mimika_2012.pdf.
- [13] SA, Constantino. 2012. *Colegio Interamericano de Radiologia*. March 13. Accessed August 02, 2019. http://www.webcir.org/revistavirtual/articulos/marzo13/faardit_ing_a.pdf.
- [14] Sahlu, Ida. 2019. "Estimating the association between being seropositive for cysticercosis and the prevalence of epilepsy and severe chronic headaches in 60 villages of rural Burkina Faso ." *PLOS Neglected Tropical Diseases* | <https://doi.org/10.1371/journal.pntd.0007101>.
- [15] Sotelo, Julio. 2004. "Neurocysticercosis — Is the Elimination of Parasites Beneficial?" *The New England Journal of Medicine* 280-282.
- [16] Sudewi, AA Raka et.al. 2013. "A case report of disseminated cysticercosis in Bali, Indonesia." *The Indonesian Journal of Infectious Diseases*.
- [17] Venkat, Bargavee et.al. 23 February 2016. "A comprehensive review of imaging findings in human cysticercosis." *Japan Radiological Society*.
- [18] Wandra, Toni et.al. 2016. "Neurocysticercosis Diagnosed in a Patient with Taenia saginata Taeniasis after Administration of Praziquantel: A Case Study and Review of the Literature." *Primary Health Care Volume 6, Issue 3*, DOI: 10.4172/2167-1079.1000231.
- [19] Wandra, Toni et.al. 2015. "The present situation and towards the prevention and control of neurocysticercosis on the tropical island, Bali, Indonesia." *BioMed Central*.
- [20] Welburn, Lucy B. Gripper and Susan C. 2017. "The causal relationship between neurocysticercosis infection and the development of epilepsy - a systematic review." *Infectious Diseases of Poverty BMC* DOI 10.1186/s40249-017-0245-y.